

# Periodontitis associated with endodontic lesions





Name: Habeb Abdulhamid Abdoun

Supvr: Dr.Asma Albargathi

S.N: 2996 / Y2 dent

Date: 7/3/2022

## **Objectives**

- Pathway connection between endodontic and periodontal tissue.
  - Etiology of endo-perio lesions.
- 3 Clinical diagnostic procedures.
- 4 Classification of endo-perio lesions.
- 5 Treatment of endodontic and periodontal diseases.

## Introduction

What is periodontal tissue?

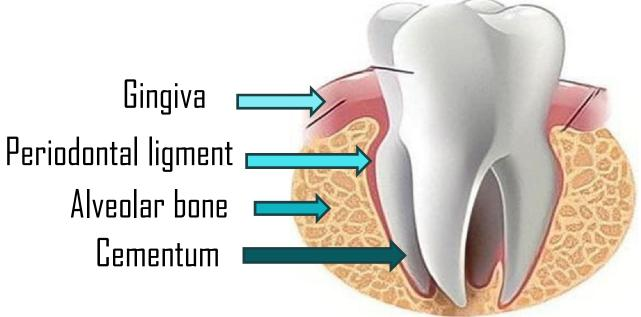

# Pathway connection between endodontic and periodontal tissue

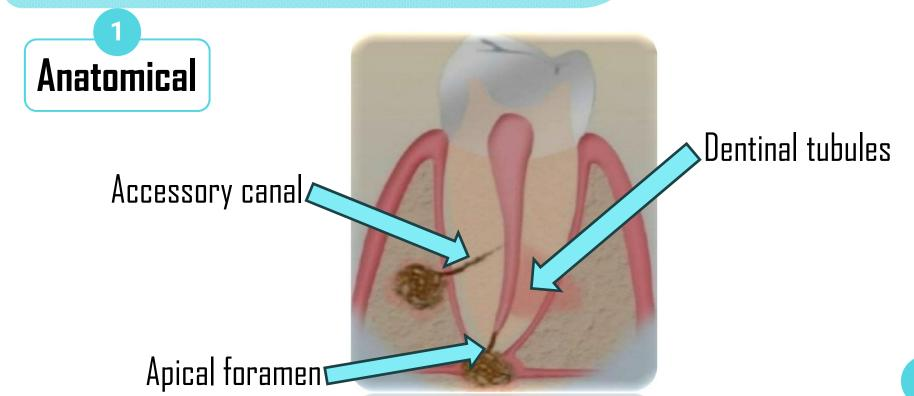

## Non-physiological

latrogenic root canal perforation

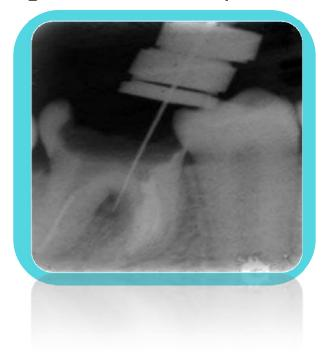

#### Vertical root fracture

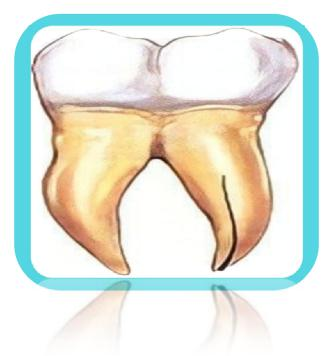

#### Etiology of endo-perio lesions

Live pathogens

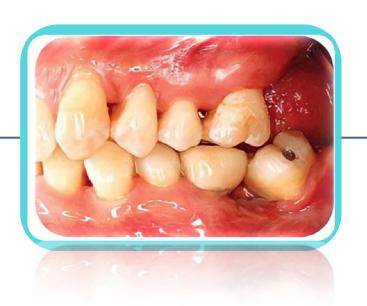

Non-living pathogens

### Live pathogens



Fungi

The major effect on periodontium is Candida albicans.

Virus

viruses is play important role in both endoperio disease example *Herpes simplex virus*.

*Racteria* 

Play role in formation and progression of both endodontic and periodontal disease for example *porphyromonas gingivalis.* 

### Non-Living pathogens



#### Extrinsic agent

Foreign bodies

#### Intrinsic agent

Cholesterol

### Clinical diagnostic procedures

- Visual examination of soft and hard tissue
- **Palpation**
- Percussion
- **Mobility**



Radiographs

Pulp vitality test

Pocket probing

Fistula tracking

8

#### Classification of endo-perio lesions

Primary endodontic lesion

Classification of periodontal disease 2014 by Dr.Khalid S Al-Fouzan.

"Periodontitis associated with endodontic lesion".

Primary periodontal lesion

Combined lesion

# Primary endodontic lesion

#### Include:-

- Chronic periapical lesion.
- Accidental perforations.

*Prognosis:-* Excellent.

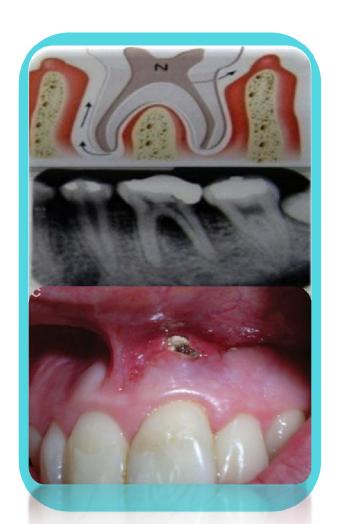

# Primary periodontal lesion

#### Include:-

- Advanced periodontal disease with or without extension to apical area.
- May Secondary endodontic involvement.

**Prognosis:-** Depends on extent of periodontitis, and patient maintenance therapy.

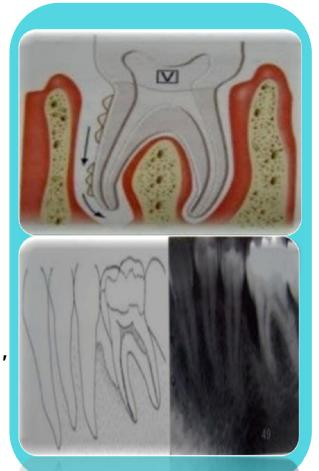

## Combined lesion

#### Include:-

It arises when an endodontic disease progressing coronally joins with an infected periodontal pocket progressing apically.

**Prognosis:-** Depends on patient maintenance therapy for periodontal disease and root canal therapy to remove periapical lesion.

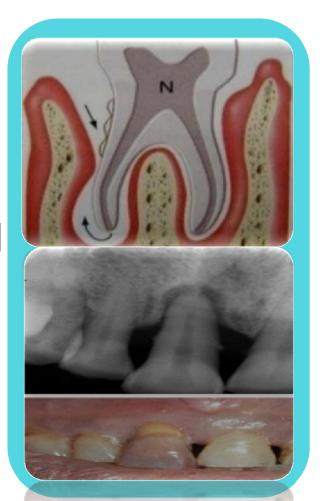

In these statistics carried out by the journal of periodontology, the relative distribution conducted from 2009 to 2012 shows the prevalence of periodontitis in adults in the America.

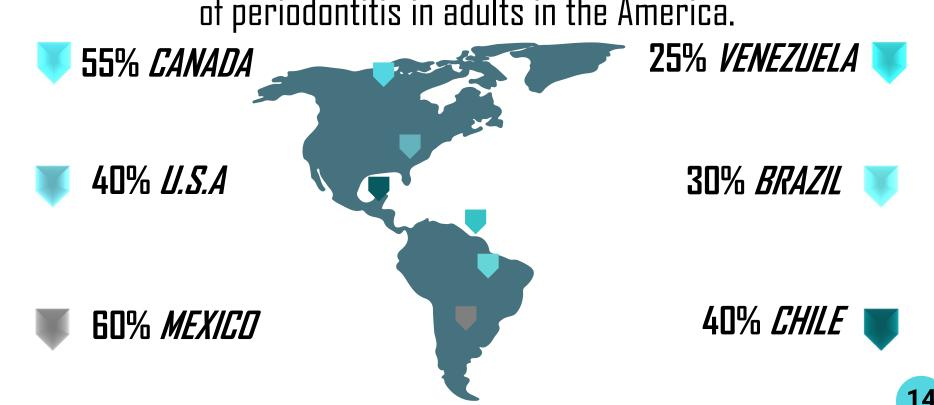

### Treatment of endodontic and periodontal diseases

Primary
endodontic
lesion
Primary
periodontal
lesion

Root canal treatment

Scaling and root planing

Combined lesion

1- Root canal treatment 2-Scaling and root planning

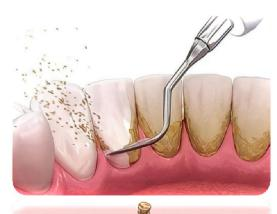

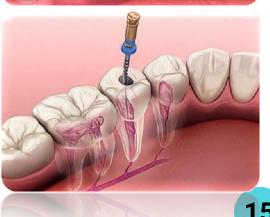

### Conclusion

So perio-endo lesion can have various pathogenesis which ranges from simple to complex, to make a correct diagnosis the dentist should have understood the lesions well, so a good diagnosis with the right treatment leads to a better prognosis, at the same time it is important for a person to keep his teeth and Periodic review of the dentist.

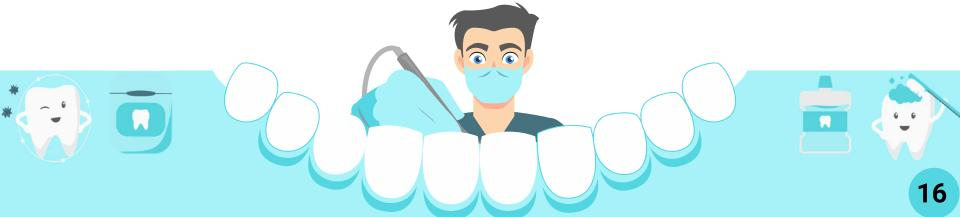

#### References

- Alshawwa H, Wang JF, Liu M, Sun SF. Successful management of a tooth with endodontic-periodontal lesion: A case report. *World J Clin Cases*. 2020;8(20):5049-5056. doi:10.12998/wjcc.v8.i20.5049
- Oved-Peleg E, Lin S. *Refuat Hapeh Vehashinayim (1993)*. 2005;22(3):43-91.
- AI-Fouzan KS. A new classification of endodontic-periodontal lesions. *Int J Dent*. 2014;2014:919173. doi:10.1155/2014/919173
- Eke PI, Dye BA, Wei L, et al. Update on Prevalence of Periodontitis in Adults in the America: NHANES 2009 to 2012. *J Periodontol*. 2015;86(5):611-622. doi:10.1902/jop.2015.140520
- Shenoy N, Shenoy A. Endo-perio lesions: diagnosis and clinical considerations. *Indian J Dent Res*. 2010;21(4):579-585. doi:10.4103/0970-9290.74238
  - Grudianov Al, Makeeva MK, Piatgorskaia NV. *Vestn Ross Akad Med Nauk*. 2013;(8):34

